

Severe Serotonin Syndrome

Závažný serotoninový syndrom

Dear Editors,

Serotonin syndrome (SS) is a rare and potentially life-threatening condition. It results from excessive serotonin effect on the central and peripheral nervous system. Serotonin (5-HT) is an excitatory neurotransmitter involved in the regulation of wakefulness, affective behaviour, and regulation of autonomic functions such as vascular tone, gastrointestinal motility and thermoregulation [1,2].

The onset of SS ranges from several hours to several weeks after the administration of serotonergic drugs (Tab. 1). SS is difficult to detect as the signs can run from mild to life-threatening symptoms involving mental status changes (anxiety, agitation, visual hallucinations, restlessness, disorientation and coma), autonomic instability (hyper-/hypotension, tachycardia, tachypnea, diarrhea, mydriasis, hyperthermia) and neuromuscular hyperactivity (muscle rigidity, tremors, nystagmus, myoclonus, ocular clonus, hyperreflexia). Several diagnostic criteria have been published (Sternbach's Criteria, Radomski's Criteria and more sensitive and specific Hunter's Criteria in Tab. 2). The seven clinical features are associated with serotonin toxicity: clonus, agitation, diaphoresis, tremor, hyperreflexia and hypertonicity with temperature > 38 °C [2–4]. Mild symptoms usually resolve within 24 hours of cessation of the serotonergic drugs. Severe cases may manifest as severe hyperthermia, seizure, rigidity, respiratory arrest, or even death [1,5].

No specific laboratory abnormality is diagnosed in SS. The blood level of serotonin does not correlate with the severity of the condition as it does not reflect the intrasynaptic serotonin level. In cases of severe serotonin toxicity with muscular hypertonicity and rhabdomyolysis we can observe electrolyte derangements, metabolic acidosis, elevated creatinine levels and increased serum aminotransferase [4,6].

Selective serotonin reuptake inhibitors (SSRI) are the most frequently reported drugs associated with SS. When SS is recognised, immediate withdrawal of the causative drug is necessary. Supportive care is

the mainstay of the treatment. Anxiety and agitation can be managed with benzodiazepines and serotonin symptoms can be managed with the 5-HT_{1A/2A} receptor antagonist cyproheptadine or chlorpromazine. Severe cases of hyperthermia may require neuromuscular paralysis and intubation. Antipyretic agents do not help, because hyperthermia is caused by muscle hypermetabolism. Only early diagnosis and treatment can prevent complications such as the development of multiple organ dysfunction syndrome and death [1,2,6].

A 51-year-old female was presented to our emergency department early in the morning for dyspnoea, significant arthralgia, psychomotor unrest, and tremor. Physical examination showed mydriasis, tachycardia (110/min), arterial hypertension (160/100 mm Hg), elevated respiratory rate (24/min) and raised temperature (39 °C). According to the medical history, the patient had been repeatedly prescribed analgesic drugs (meloxicam, indomethacin and tramadol). She had asthma bronchiale treated with the inhaled corticosteroid budesonide in fixed combination with formoterol (160/4.5 mg). Further medication of the patient included ivabradine (10 mg/d) for sinus tachycardia, psychiatric medications paroxetine (60 mg/d), trazodone (300 mg/d), chlorprothixen (50 mg/d) and bromazepam (2 mg/d). According to the patient's medical history confirmed lately by a family member, the patient was virtually housebound due to pain. She combined various analgesics and antidepressants, 2 days before admission she had even increased doses by herself. During the examination, the patient suffered from a collapse. An electromechanical dissociation was diagnosed and cardiopulmonary resuscitation (CPR) was initiated (lasting for 5 min). Severe metabolic acidosis was found. A nasogastric tube was passed and showed the presence of a variety of drugs in the stomach contents. Samples for toxicological testing were sent. The electrocardiography (ECG) showed 0.5-mm ST segment depression in I and aVL leads. Computed to-

The authors declare they have no potential conflicts of interest concerning drugs, products, or services used in the study.

Autoři deklarují, že v souvislosti s předmětem studie nemají žádné komerční zájmy.

The Editorial Board declares that the manuscript met the ICMJE "uniform requirements" for biomedical papers.

Redakční rada potvrzuje, že rukopis práce splnil ICMJE kritéria pro publikace zasílané do biomedicínských časopisů.

**M. Káňová¹, J. Ďuricová^{2,3},
J. Slonková⁴, V. Marcián⁴, P. Ševčík^{1,5}**

University Hospital Ostrava, Czech Republic:

¹ Department of Anaesthesiology and Intensive Care Medicine

² Institute of Clinical Pharmacology

³ Department of Pharmacology, Faculty of Medicine, University of Ostrava

⁴ Department of Neurology

⁵ Department of Intensive Medicine, of Emergency Medicine and Forensic Studies, Faculty of Medicine, University of Ostrava



MUDr. Marcela Káňová
Department of Anaesthesiology and Intensive Care Medicine
University Hospital Ostrava
17. listopadu 1790
708 52 Ostrava-Poruba
Czech Republic
e-mail: marcela.kanova@fno.cz

Accepted for review: 2. 4. 2017

Accepted for print: 16. 10. 2017

mography (CT) of the chest was negative for pulmonary embolisms, while CT of the brain demonstrated an oedema.

The patient was admitted to the intensive care unit (ICU) after CPR for asystole of unclear aetiology. On admission, sedation (sufentanil, midazolam) and artificial pulmonary ventilation were started and rescue therapy was initiated. We observed significant circulatory instability combined with

Tab. 1. Mechanisms of serotonin excess.

	Mechanism of increased serotonin activity	Drug
1	increased synthesis	L-tryptophan
2	increased release	amphetamines, cocaine, ecstasy, opioids
3	decreased reuptake	TCA: amitriptyline, imipramine etc. SSRI: sertraline, fluoxetine, citalopram etc. SNRI: venlafaxine, duloxetine other antidepressant: trazodone opioids: fentanyl, tramadol etc.
4	decreased metabolism	MAOI: moclobemide, selegiline, linezolid, methylene blue
5	serotonin 5-HT receptors agonism	LSD, triptans, mirtazapine, buspirone
6	increased 5-HT receptor sensitivity	lithium
7	others	antiemetics: metoclopramide, ondansetron, palonosetron, etc. antiepileptic drugs: carbamazepine, valproic acid

TCA – tricyclic antidepressants, SSRI – selective serotonin reuptake inhibitors, SNRI – serotonin noradrenalin reuptake inhibitors, MAOI – monoamine oxidase inhibitors, LSD – lysergic acid diethylamide, 5-HT – 5-hydroxytryptamine

Tab. 2. Hunter’s Serotonin Toxicity Criteria (sensitivity 84%, specificity 97%).

In the presence of a serotonergic agent, any one of:

1. spontaneous clonus
2. inducible clonus and agitation or diaphoresis
3. ocular clonus and agitation or diaphoresis
4. tremor and hyperreflexia
5. hypertonic and temperature > 38 °C and ocular clonus or inducible clonus

sinus tachycardia (up to 160/min) and administered high doses of norepinephrine and esmolol. The level of leukocytes was 20,000. Blood and urine samples were sent for cultivation. Additionally, antimicrobial agents were administered (levofloxacin, piperacillin/tazobactam) and anti-oedematous therapy (osmotherapy with 10% NaCl) was applied to reduce cerebral oedema. Facial myoclonus was observed as well as subsequent spasms of the entire body. Electroencephalography (EEG) revealed nonspecific epileptic graphoelements. Higher doses of benzodiazepines (midazolam 15 mg/h) were required to manage persisting generalized myoclonus. A neuro-blocking agent – cisatracurium (20 mg) – was administered due to the interference with artificial ventilation. The initial pH after admission to our ICU was 7.1, BE 14.6 with lactate 20 mmol/l. We started with differential diagnosis of severe me-

tabolic acidosis. Testing for ethanol, methanol and ketones showed negative results, renal functions were normal. Toxicological testing for antidiabetic drugs was negative, but the presence of many substances: analgesic drugs (codeine, tramadol, meloxicam and acetaminophen), antidepressants (trazodone, paroxetine), anxiolytic drugs (hydroxyzine, midazolam) and chlorprothixen, was confirmed. The patient was continuously febrile, requiring sedation (midazolam 10–15 mg/h and sufentanil 10 µg/h) and physical cooling, but the effect was disputable. Antipyretics (acetaminophen, 4 g/day) were ineffective.

By day 2, the patient’s serum laboratory findings showed an increased leucocytosis (30,000). She developed oliguria, serum myoglobin levels reached 14.434 mg/l during the day, and therefore, continuous renal replacement therapy (CRRT) was initiated.

The laboratory evaluation excluded a systemic disease. She developed pneumonia (*Candida albicans* and *Aspergillus fumigatus*) and voriconazole was added to the treatment.

By day 4, her white blood cell count started to decrease, the metabolic acidosis resolved, but myoglobinaemia decreased only slowly. However, the patient’s circulatory system was still unstable. A transcranial Doppler (TCD) showed no signs of intracranial hypertension. Electroencephalography was performed repeatedly, generalized triphasic waves were observed, but without specific epileptic discharges (Fig. 1). Tracheostomy was performed and sedation was subsequently reduced. Finally, on day 5-serotonin syndrome was diagnosed in co-operation with clinical pharmacologist and neurologists. The clinical triad characteristic for SS was confirmed: mental changes prior to sedation (agitation, delirium), vegetative instability (sweating, fever, tachycardia) and myoclonus accompanied by rhabdomyolysis and muscular rigidity. New potential serotonergic drugs were stopped (opioid agent sufentanil and prokinetic agent metoclopramide, antibiotic levofloxacin- inhibitor CYP3A4), benzodiazepines continued and anti-serotonergic therapy (chlorpromazine plus cyproheptadine) were initiated. An initial dose of 12 mg of cyproheptadine was administered and then 2 mg every 2 h to a max. dose of 32 mg/day. Maintenance dosing of 8 mg every 6 h was administered on the following days. The patient’s clinical condition improved. However, the long-term prognosis was very unfavourable and 16 days later the patient appeared as coma vigil.

Severe SS toxicity may develop into a life-threatening condition with muscular rigidity, hyperthermia and coma. Symptoms with escalating toxicity, if left untreated, may result in complications including metabolic acidosis, rhabdomyolysis, disseminated intravascular coagulation, seizures and death [2]. The case report detailed above is an example of a severe case of SS which developed into coma vigil due to an untimely diagnosis of the condition. The patient’s medical history as well as serum toxicological analysis revealed the presence of several serotonergic drugs, antidepressants (trazodone, paroxetine) and analgesics (tramadol, codeine) [3,4]. Antidepressants may be the most commonly implicated drugs associated with SS [7–9]. The lack of monitoring of the potential iatrogenic adverse in-

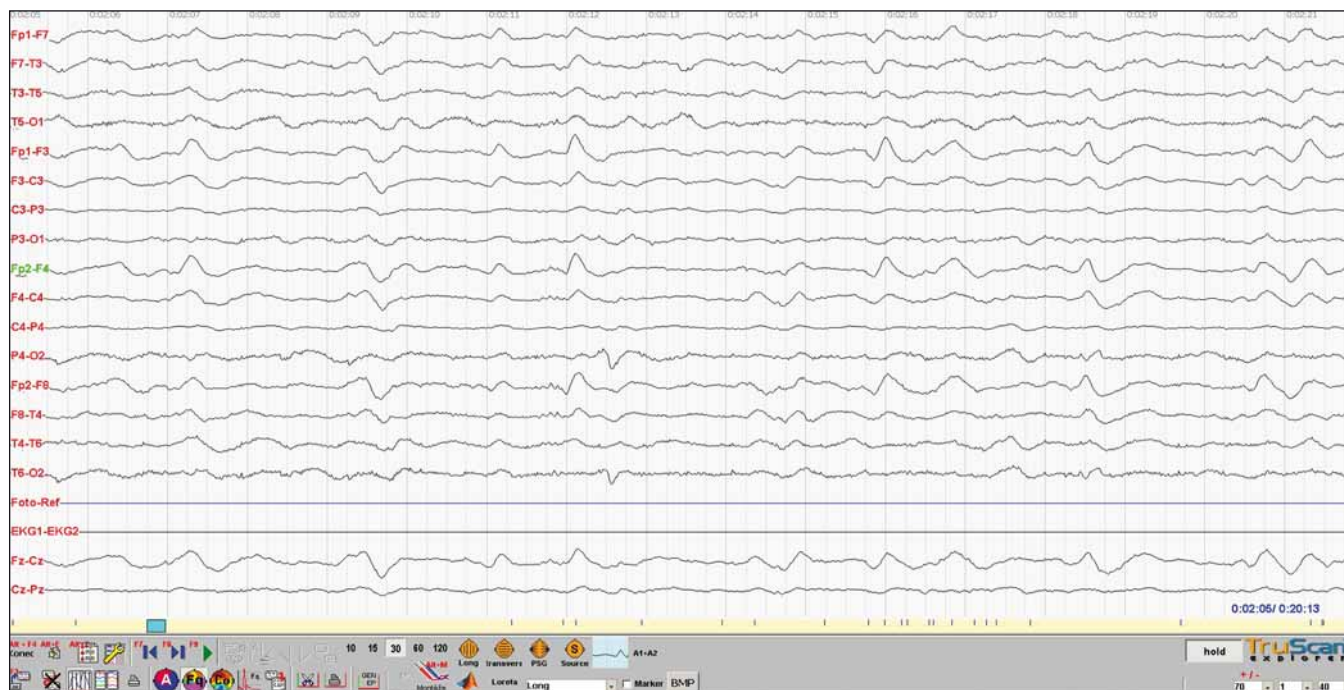

Fig. 1. Generalized triphasic waves occurred on low voltage non-specific abnormal delta background. No photic stimulation effect. No epileptiform discharges. EEG supports suspicion on severe metabolic encephalopathy.

teractions was a significant factor for the untimely diagnosis of SS.

The presented case demonstrates the necessity to consider drug interactions. It is highly challenging for clinicians to identify therapeutic combinations that may increase the risk of SS. Serotonin toxicity presents as a triad of symptoms of mental-status changes, autonomic hyperactivity and neuromuscular abnormalities. Early recognition of SS and discontinuation of offending drugs are vital for successful management of this serious adverse reaction.

References

1. Prokeš M, Suchopár J. Serotoninový syndrom: co bychom o něm měli vědět. *Med praxi* 2014;11(5): 226–30.
2. Rastogi R, Swarm RA, Patel TA. Case scenario: Opioid association with serotonin syndrome, implications to the practitioners. *Anesthesiology* 2011;115:1291–8. doi:10.1097/ALN.0b013e31823940c0.
3. Cooper BE, Sejnowski CA. Serotonin syndrome: recognition and treatment. *AACN Adv Crit Care* 2013;24(1): 15–20. doi: 10.1097/NCL.0b013e31827e6cc6.
4. Mohr P. Serotoninový syndrom – diagnostika, terapie, prevence. *Psychiatr prax* 2001;3:117–20.
5. Sternbach H. The serotonin syndrome. *Am J Psychiatry* 1991;148(6):705–13. doi: 10.1176/ajp.148.6.705.
6. Ables AZ, Nagubilli R. Prevention, diagnosis and management of serotonin syndrome. *Am Fam Physician* 2010;81(9):1139–42.
7. Sato Y, Nakamura K, Yasui-Furukori N. Serotonin syndrome induced by the readministration of escitalopram after a short-term interruption in an elderly woman with depression: a case report. *Neuropsychiatr Dis Treat* 2015;11:2505–7. doi: 10.2147/NDT.S92081.
8. Prakash S, Belani P, Trivedi A. Headache as a presenting feature in patients with serotonin syndrome: a case series. *Cephalalgia* 2014;34(2):148–53. doi: 10.1177/0333102413495968.
9. Lamberg JJ, Gordin VN. Serotonin syndrome in a patient with chronic pain polypharmacy. *Pain Med* 2014;15(8):1429–31. doi: 10.1111/j.1526-4637.2012.01468.x.